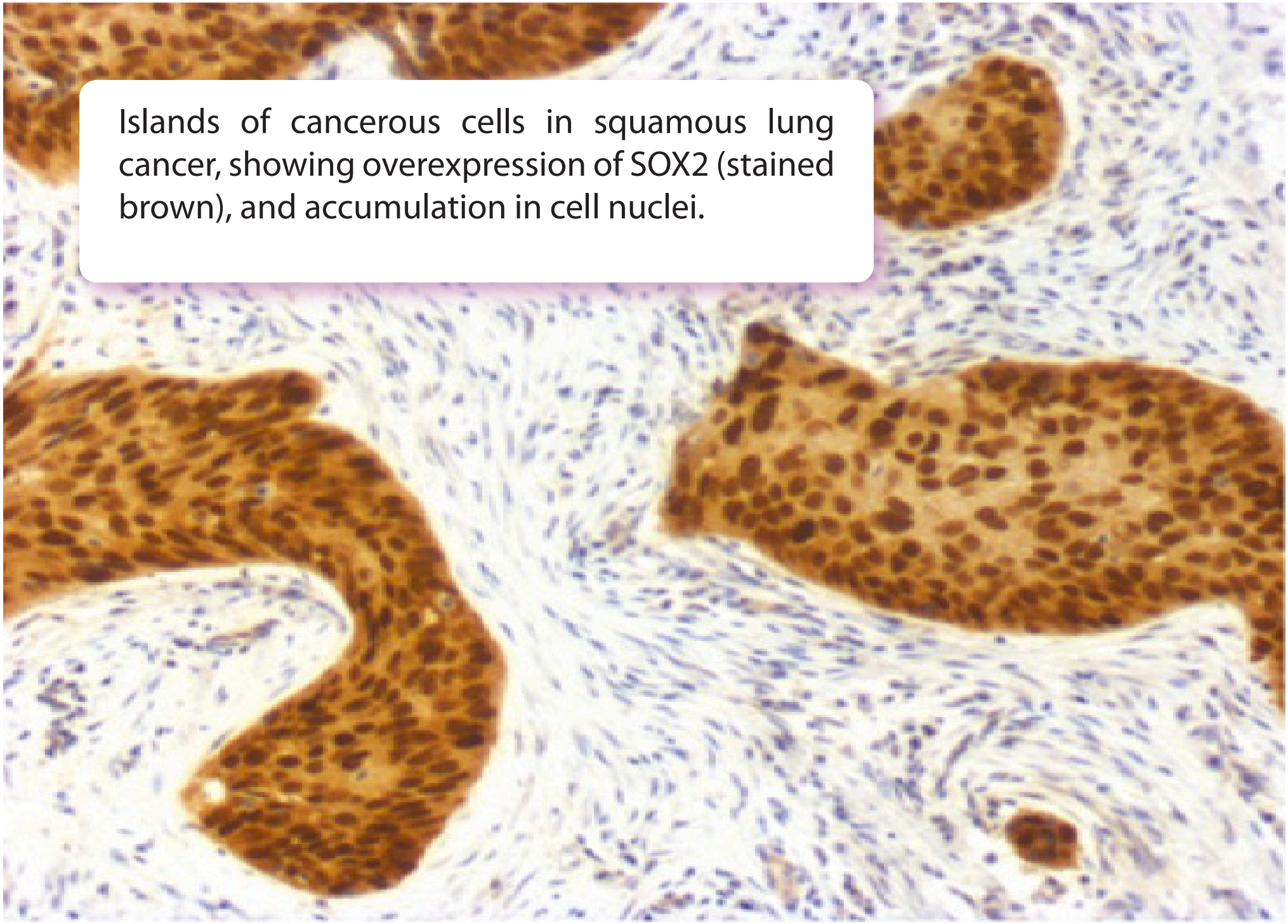


Islands of cancerous cells in squamous lung cancer, showing overexpression of SOX2 (stained brown), and accumulation in cell nuclei.